

Arthroscopic Repair of Bucket Handle Medial Meniscal Tear

Sachin Tapasvi¹

19 year old female dancer presented with pain and locking with no instability. She walked with antalgic gait with rom of 10 degree to 130 degree. The anterior drawers was grade 1 with firm end point and McMurray's test was positive. A previous surgery in form of transportal ACL reconstruction

was done. MRI revealed a bucket handle tear of medial meniscus. This video demonstrates the Outside In technique of medial repair of the bucket handle tear

Keywords: bucket handle tear, medial meniscus, arthroscopic repair



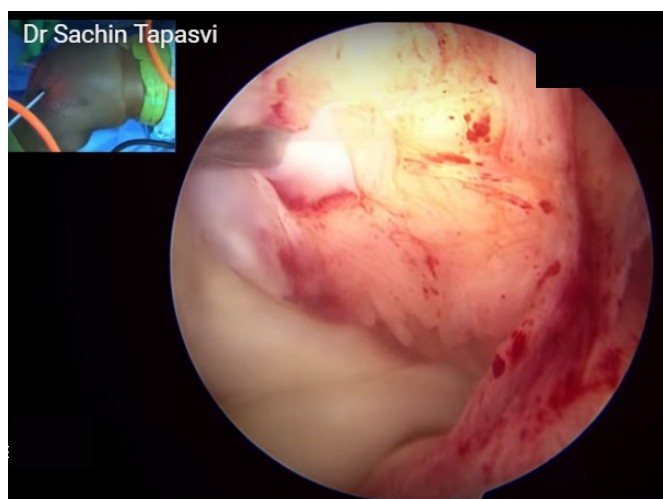

Scan the code to watch the video or visit www.asianarthroscopy.com

¹Orthopaedic Speciality Clinic, Pune Maharashtra.

Address of Correspondence

Dr Sachin Tapasvi
Orthopaedic Speciality Clinic, Pune Maharashtra.
Email: stapasvi@gmail.com



Dr. Sachin Tapasvi

© 2019 Tapasvi S | Asian Journal of Arthroscopy | Available on www.asianarthroscopy.com | doi:10.13107/aja.2456-1169.v04i01.009

This is an Open Access article distributed under the terms of the Creative Commons Attribution Non-Commercial License (<http://creativecommons.org/licenses/by-nc/3.0>) which permits unrestricted non-commercial use, distribution, and reproduction in any medium, provided the original work is properly cited.

Conflict of Interest: NIL
Source of Support: NIL

How to Cite this Article

Tapasvi S. Arthroscopic Repair of Bucket Handle Medial Meniscal Tear. Asian Journal of Arthroscopy Jan - April 2019;4(1):38